L.METGE

H, 71ans

Pneumopathie trainante









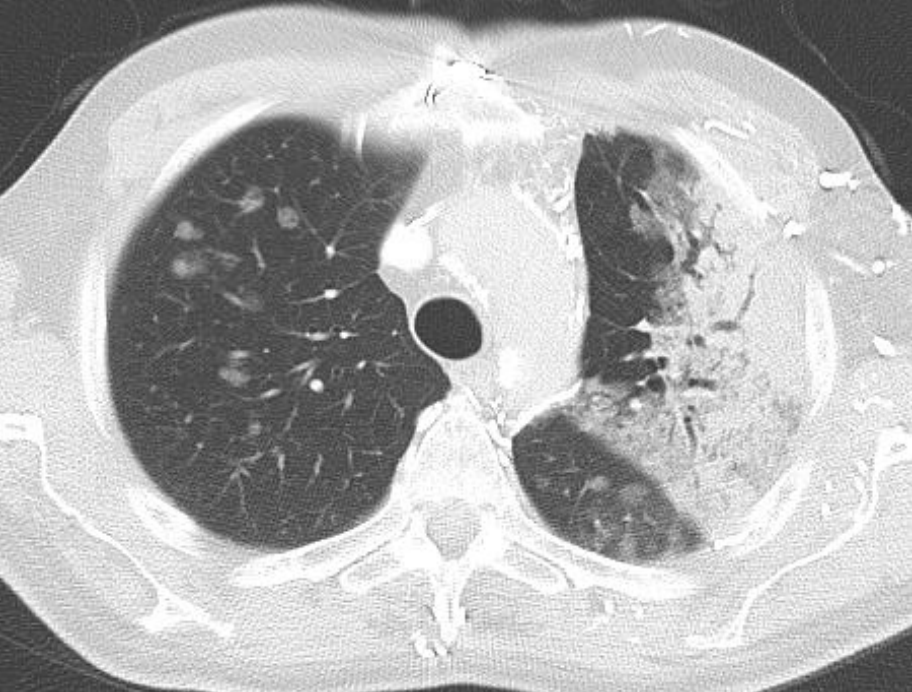

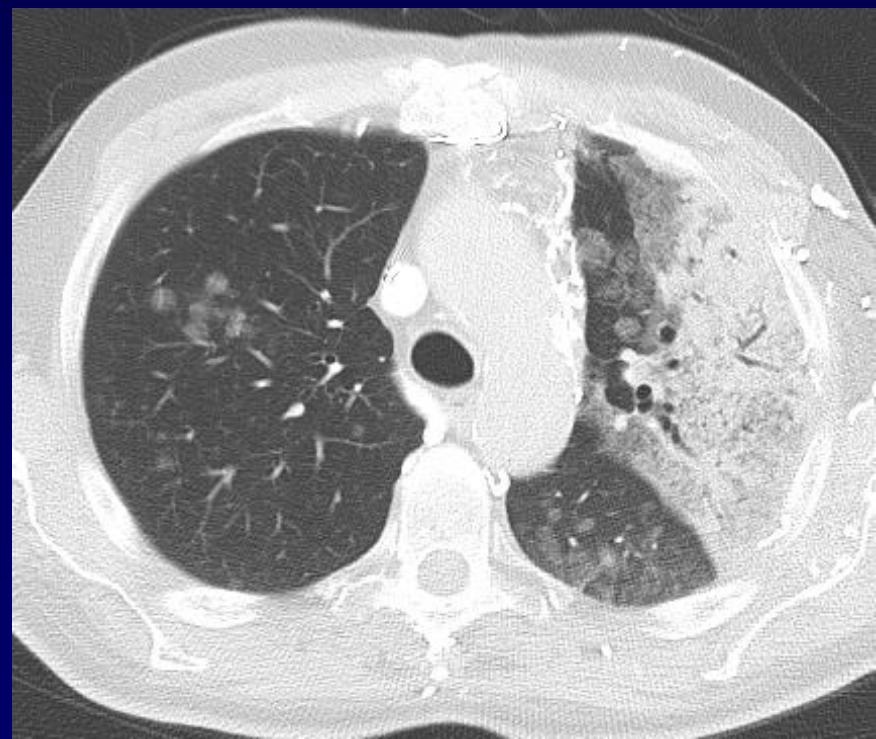

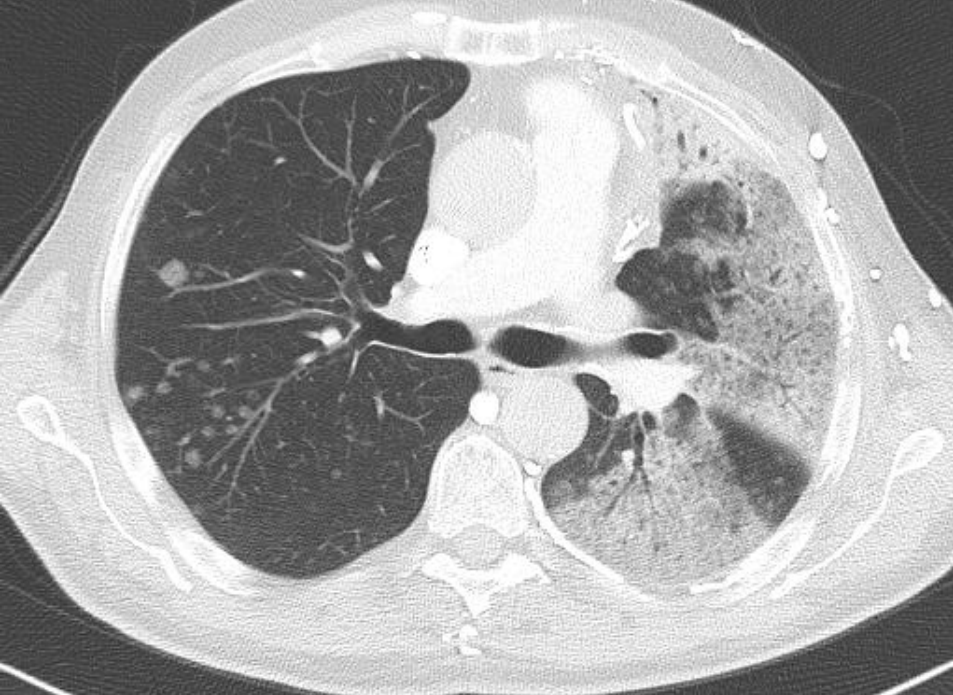

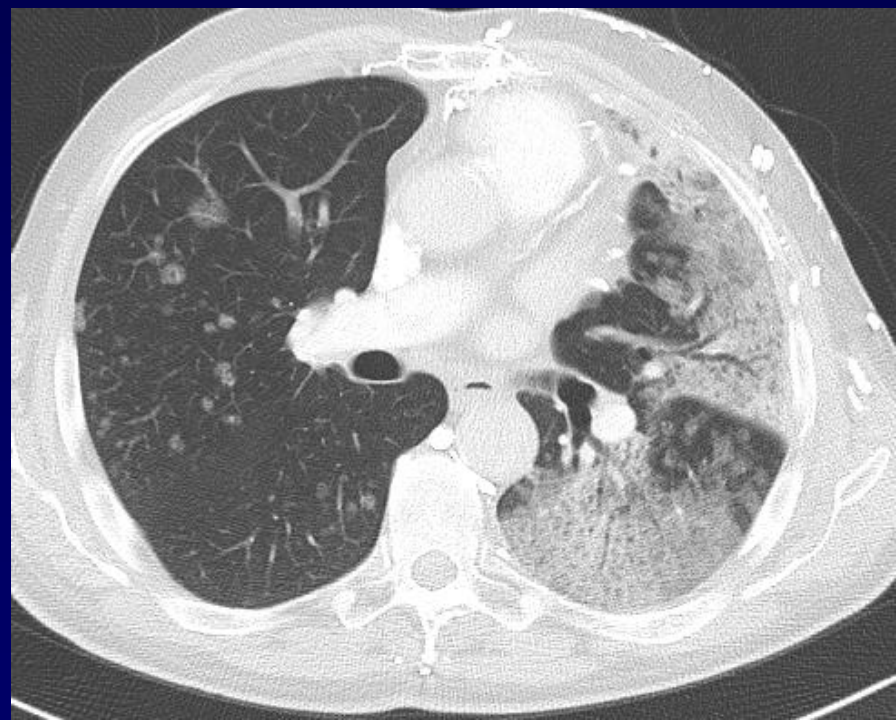

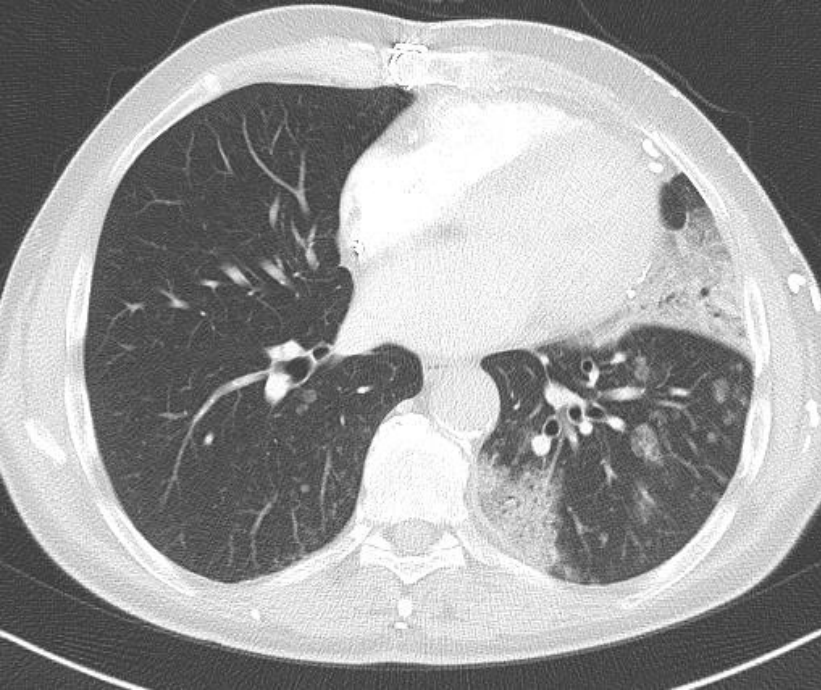

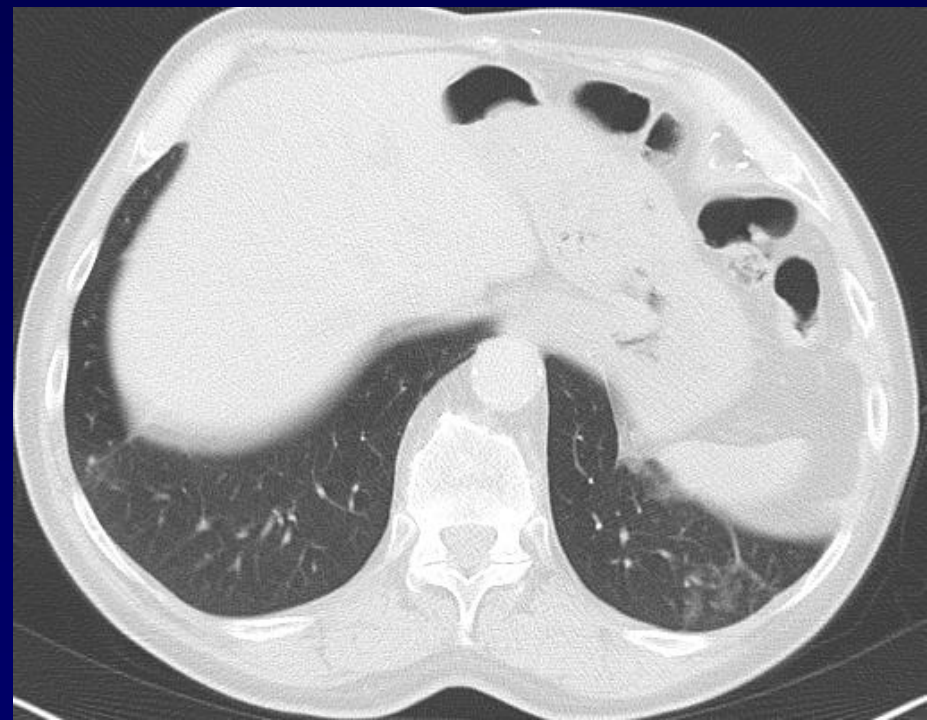

Diagnostic ?



Diagnostic

Comblement alvéolaire assez systématisé

Nodules



Diagnostic

Adénocarcinome bronchique mucineux

Ex carcinome bronchiolo alvéolaire